

MULTIPLE (ERUPTIVE) CHERRY ANGIOMAS



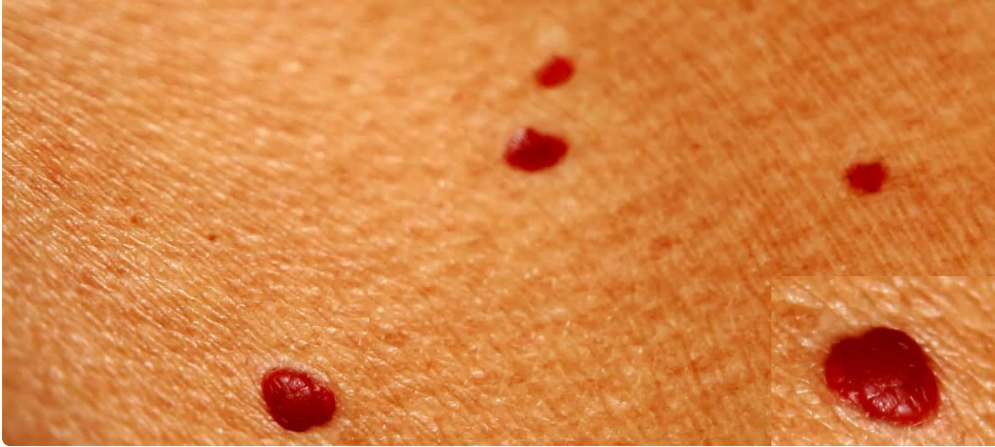

Secondary Skin Lesions Chart



SKIN ATROPHY Thin and wrinkled skin		
CRUST Dried fluid over injured skin		
EXCORIATION Scratches with loss of top layer of skin.		
LICHENIFICATION Thick skin with prominent skin markings		
EROSION Loss of the top layer of skin		
ULCER Loss of the epidermis along with part of dermis		
FISSURE Linear breaks extending to the dermis		
SCALE White flakes due to increased cell turnover		
SCAR Replacement of normal tissue with fibrous tissue		



LifePathdoc

Typical Benign Skin Sores Connected to actinic keratosis, actinic cheilitis is a precancerous problem that generally appears on the reduced lips. Scaly patches or consistent roughness of the lips might exist. Less usual symptoms consist of swelling of the lip, loss of the sharp boundary in between the lip and skin, and noticeable lip lines. Actinic cheilitis might advance into intrusive squamous cell carcinoma if not treated. This is specifically vital for lesions that begin bleeding, develop pain, or display uneven borders or differed coloration patterns. The main worry pertaining to seborrheic keratoses comes when they create a deep brownish color, as this coloring can sometimes look similar to dangerous melanoma skin cancers cells.

How to tell if a skin sore is benign?

1. Symmetry fit, colour and structure. Stable or gradually evolving. Absence of
2. spontaneous bleeding (blood loss or ulceration might be because of recent injury).

Deadly Skin Sores: What Are The Warning Signs To Watch For?

Sun exposure can set off excess melanin manufacturing, leading to freckles, age spots, and other dark patches on the skin. Allergies to plants, chemicals, or insect bites can create sores like hives or breakouts. Skin is the biggest body organ on the body, and dealing with it is important for good health and wellness. Looking into skin to check for modifications or irregularities is just one of the very best methods to detect any kind of possible troubles. Cells gotten rid of during the procedure might be checked to see if they show signs of cancer cells. Individualized treatment makes sure that skin sore removal is both risk-free and efficient, with focus to cosmetic outcomes and overall skin wellness. Despite the fact that many sores of the skin are safe, an expert analysis makes sure precise medical diagnosis and suitable treatment. Asymmetry refers to when one half of a mole or spot doesn't match the various other half in dimension, shape, or color. Healthy moles tend to be in proportion, with both sides looking fairly comparable. If you notice any type of adjustments in color, size, appearance, and shape, talk to your doctor right away. Recognizing what to search for could literally save your life or the life of somebody you care about. Let's check out the essential indicators of skin cancer you should never ignore and when it's time to seek advice from a dermatology carrier at Calkin & Boudreaux. When you acknowledge a benign lesion, it can put your mind secure, and there may also be steps you can take to deal with the place on your own.

- Shielding your skin is the most effective way to decrease your risk of skin cancer.
- Benign moles usually have an uniform shade, such as brownish or black, while skin cancer lesions may show multiple shades, consisting of shades of brown, black, red, white, or blue.
- Monitor any area that exceeds this dimension threshold or a smaller sized mole that starts growing rapidly.
- Yearly extensive skin exams are usually suggested for all grown-up patients, with certain emphasis on individuals over 45 or those with elevated skin cancer cells risk elements.
- Most people have some kind of skin marks, such as blemishes and moles.

Right here's more concerning how to establish whether your mole is healthy or possibly a reason for concern. Nevertheless, if the illness is identified before it spreads, it is very curable. According to the National Cancer Cells Institute, the estimated five-year survival rate for people whose cancer malignancy is identified early is about 99 percent. Moles vary in shape and size; nevertheless, they are all normally round, a little elevated, and regular fit. Sores like skin tags and cherry angiomas can run in families, with moms and dads passing down a proneness to their youngsters. If a part of the mole appears newly raised, or increased from [Explore Cryosonic's skincare solutions](#) the skin, have it checked out by a doctor. Cancer malignancy lesions frequently grow in dimension or modification in height rapidly. Yet some changes can signal early stage skin cancer, and acknowledging the distinction early can make therapy much less complex and a lot more efficient. A melanocytic naevus can be histologically classified as a junctional, substance, or facial naevus depending upon the place of nests of naevus cells. When captured early, the 5-year survival price for several cancers cells mores than 90%, many thanks largely to ACS. This technique uses controlled warmth to eliminate or destroy the sore. Cryotherapy utilizes liquid nitrogen to ice up and ruin unusual tissue.

The Warning Signs Of Skin Cancer Cells

You should see a skin doctor if you discover any type of adjustments in your moles or if you have a new mole that looks uncommon. In addition, if you have a family members history of cancer malignancy or an individual background of skin cancer, normal skin checks are vital. Also if your moles show up regular, it's a great concept to have a skin doctor examine them during your annual skin examination. An expert analysis can give satisfaction and make sure that any type of dubious moles are resolved promptly. There are a lot of other benign skin developments, including cysts, lipomas, freckles, and much more. Whenever an unusual skin development takes

place, a visit to MD Blood vessel & Skin Specialists is a wise choice, because skin cancers are easiest to treat with early diagnosis. They might be colored or flesh-toned, and they differ in size, shape, and structure. Some skin sores, such as hives or reactions to insect bites, are temporary. Usual moles and plantar verrucas (verrucae) are benign however originated from the human papilloma virus (HPV). Various other types have a genetic or developmental origin. The development of many moles (moles) along with lipomas (fatty swellings) reveals domestic patterns and starts throughout very early life phases. A melanoma is a type of skin cancer that establishes in the cells (melanocytes) that generate the pigment that provides color to your skin, hair and eyes. The tumors usually contain melanin which makes them dark in color however in many cases, they can be without any type of pigment.